

Chiara Zanchi, MD; Alessandro Boscarelli, MD; Elisabetta Cattaruzzi, MD; Egidio Barbi

0196-0644/\$-see front matter

Copyright © 2020 by the American College of Emergency Physicians.

<https://doi.org/10.1016/j.annemergmed.2020.12.005>

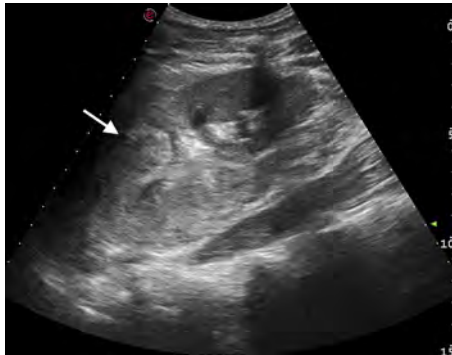

Figure 1. Abdomen ultrasonography was not able to identify a normal structure of the upper pole of the left kidney, which appeared to be replaced by a large hematoma (arrow).



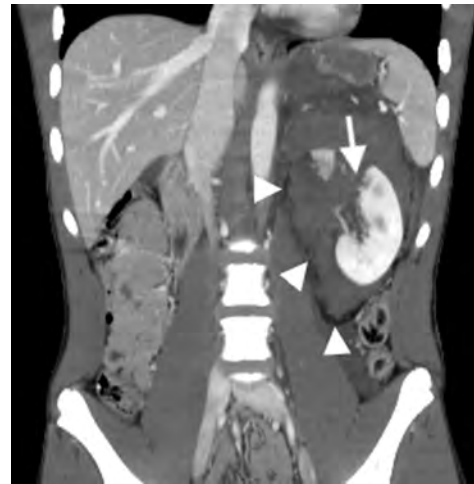

Figure 2. CT with intravenous contrast showed a complete laceration of the superior pole of the left kidney (grade IV according to the American Association for the Surgery of Trauma classification system) (arrow). A large abdominal hematoma surrounded the left kidney (15×9×9 cm) and ran down to the psoas muscle (arrowheads).

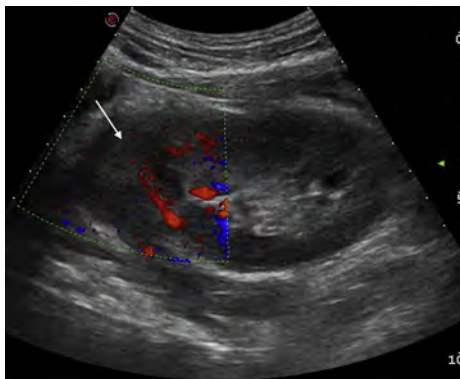

Figure 3. One month after the trauma, color Doppler ultrasonography showed the reappearance of a vascular signal in the upper pole of the left kidney (arrow).

[Ann Emerg Med. 2021;77:592.]

A 15-year-old previously healthy boy was admitted for a blunt abdominal trauma owing to a cycling crash. On admission he was alert; blood pressure and pulse rate were 145/95 mm Hg and 75 beats/min, respectively. Physical examination result was remarkable for severe left-sided flank pain with guarding. No others injuries were found. His urine was like blood and laboratory tests showed a normal hemoglobin level, at 13.5 g/dL, with hematocrit level 40.9%.

An abdominal ultrasonographic scan showed major left kidney trauma (Figure 1). A computed tomographic (CT) scan confirmed a grade IV renal laceration, according to the American Association for the Surgery of Trauma classification (Figure 2).

For the diagnosis and teaching points, see page 630.

To view the entire collection of Images in Emergency Medicine, visit www.annemergmed.com.

The view(s) expressed herein are those of the authors and do not reflect the official policy or position of Brooke Army Medical Center, 4th Infantry Division, the US Army Medical Department, the US Army Office of the Surgeon General, the Department of the Army, the Department of the Air Force and Department of Defense, or the US government.

1. Whiting PF, Rutjes AWS, Westwood ME, et al. Quadas-2: a revised tool for the quality assessment of diagnostic accuracy studies. *Ann Intern Med.* 2011;155:529-536.
2. Israni J, Lesser A, Kent T, et al. Delirium as a predictor of mortality in US Medicare beneficiaries discharged from the emergency department: a national claims-level analysis up to 12 months. *BMJ Open.* 2018;8:e021258.
3. De J, Wand APF. Delirium screening: a systematic review of delirium screening tools in hospitalized patients. *Gerontologist.* 2015;55:1079-1099.
4. Shenkin SD, Fox C, Godfrey M, et al. Delirium detection in older acute medical inpatients: a multicentre prospective comparative diagnostic test accuracy study of the 4AT and the Confusion Assessment Method. *BMC Med.* 2019;138;17.
5. MacLulich A, Ryan T, Cash H. 4AT: rapid clinical test for delirium. Available at: <https://www.the4at.com/>. Accessed December 7, 2020.
6. Mansutti I, Saiani L, Palese A. Detecting delirium in patients with acute stroke: a systematic review of test accuracy. *BMC Neurol.* 2019;50:3028-3036.
7. Bellelli G, Morandi A, Davis DHJ, et al. Validation of the 4AT, a new instrument for rapid delirium screening: a study in 234 hospitalised older people. *Age Ageing.* 2014;43:496-502.
8. Gagné AJ, Voyer P, Boucher V, et al. Performance of the French version of the 4AT for screening the elderly for delirium in the emergency department. *CJEM.* 2018;20:903-910.
9. Han JH, Wilson A, Graves AJ, et al. A quick and easy delirium assessment for nonphysician research personnel. *Am J Emerg Med.* 2016;34:1031-1036.

IMAGES IN EMERGENCY MEDICINE

(continued from p. 592)

DIAGNOSIS:

The computed tomography scan demonstrates a grade IV laceration of the left kidney superior pole. Pediatric renal injuries occur in approximately 10% to 20% of blunt abdominal trauma, being mostly low grade. Blows to the flank sustained during sports can result in isolated renal injuries, and remarkably those sustained from biking are more frequently high grade and isolated.^{1,2}

Doppler ultrasonography is the first-line diagnostic tool and is recommended for follow-up.³

CT with intravenous contrast is the imaging method of choice to determine the severity grade of trauma.

Nonoperative management represents the treatment of choice in children for all hemodynamically stable or stabilized renal injuries, including grade 4 and 5.^{1,3-5} A reduced risk of nephrectomy in children with high-grade renal injuries has been shown with a conservative approach compared with that for those undergoing early surgical intervention.⁶⁻⁸ Therefore, pediatric patients should always be referred to a pediatric surgery unit because of the higher rates of organ preservation compared with that of children admitted to adult centers.¹

The patient was monitored with serial blood tests and abdominal ultrasonography (Figure 3). He was discharged after 10 days, without need of blood transfusions.

From the Pediatric Department (Zanchi), Department of Pediatric Surgery and Urology (Boscarelli), and Pediatric Radiology Department (Cattaruzzi), Institute for Maternal and Child Health IRCCS "Burlo Garofolo," (Barbi) Trieste, Italy

REFERENCES

1. Grimsby GM, Voelzke B, Hotaling J, et al. Demographics of pediatric renal trauma. *J Urol.* 2014;192:1498-1502.
2. Darshan PP, Redshaw JD, Breyer BN, et al. High-grade renal injuries are often isolated in sports-related trauma. *Injury.* 2015;46:1245-1249.
3. Fernandez-Ibieta M. Renal trauma in pediatrics: a current review. *Urology.* 2018;113:171-178.
4. Erlich T, Kitrey ND. Renal trauma: the current best practice. *Ther Adv Urol.* 2018;10:295-303.
5. Coccolini F, Moore EE, Kluger Y, et al. Kidney and uro-trauma: WSES-AAST guidelines. *World J Emerg Surg.* 2019;14:1-25.
6. Eassa W, El-Ghar MA, Jednak R, et al. Nonoperative management of grade 5 renal injury in children: does it have a place? *Eur Urol.* 2010;57:154-161.
7. Rogers CG, Knight V, MacUra KJ, et al. High-grade renal injuries in children—is conservative management possible? *Urology.* 2004;64:574-579.
8. Jacobs MA, Hotaling JM, Beth AM, et al. Conservative management vs early surgery for high grade pediatric renal trauma—do nephrectomy rates differ? *J Urol.* 2012;187:1817-1822.